damn it, clam it!

left claw



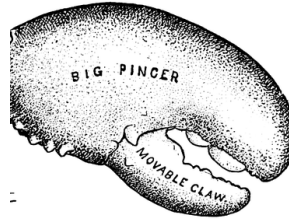

T

right claw



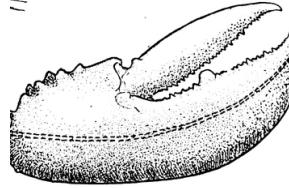

U

antennae



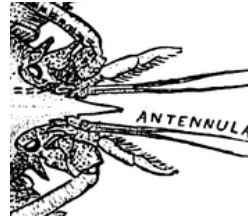

T

cephalothorax



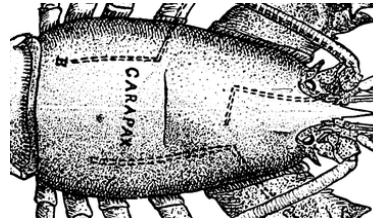

I

abdomen



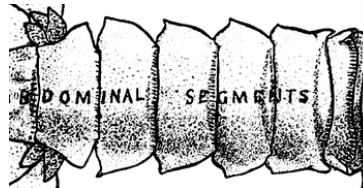

A